

Joint Examination and Injection Course

Mr Nadim Aslam
Consultant Orthopaedic Surgeon
Spire Bone and Joint Clinic

Worcestershire Knee and Hip Clinic

HAND



Trigger Finger

- Nodular thickening of flexor tendons causing catching at fibrous stenosis at the level of MCP joint
- Common in adults of all ages
- Often caused by overuse
- Common in RA



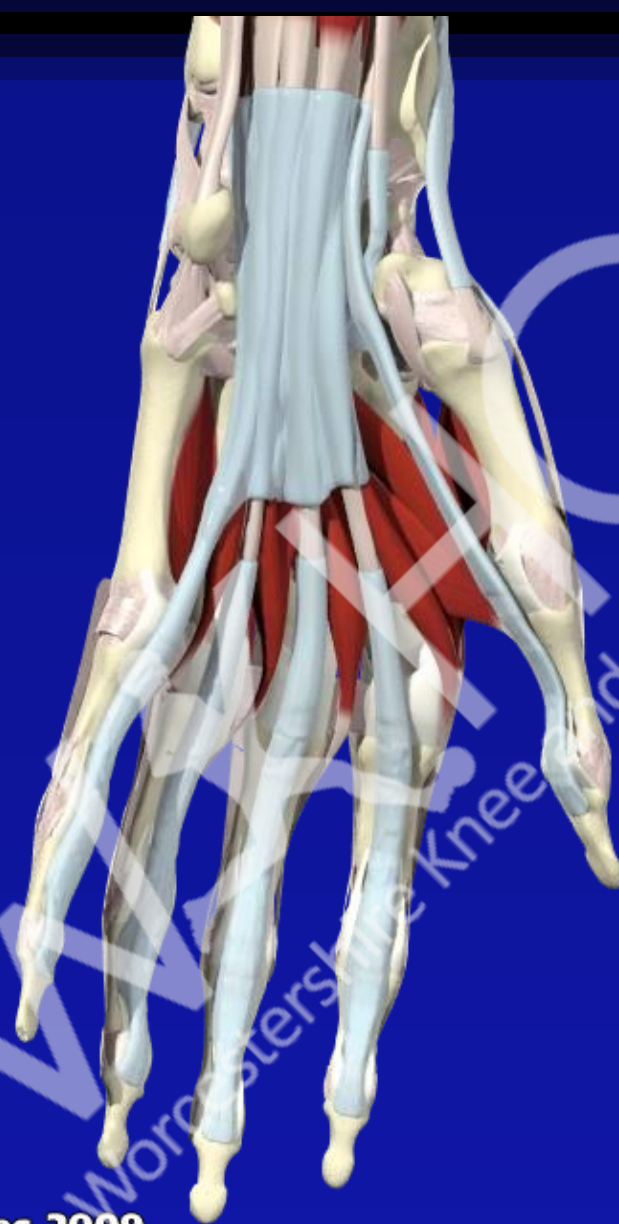

© Primal Pictures 2009





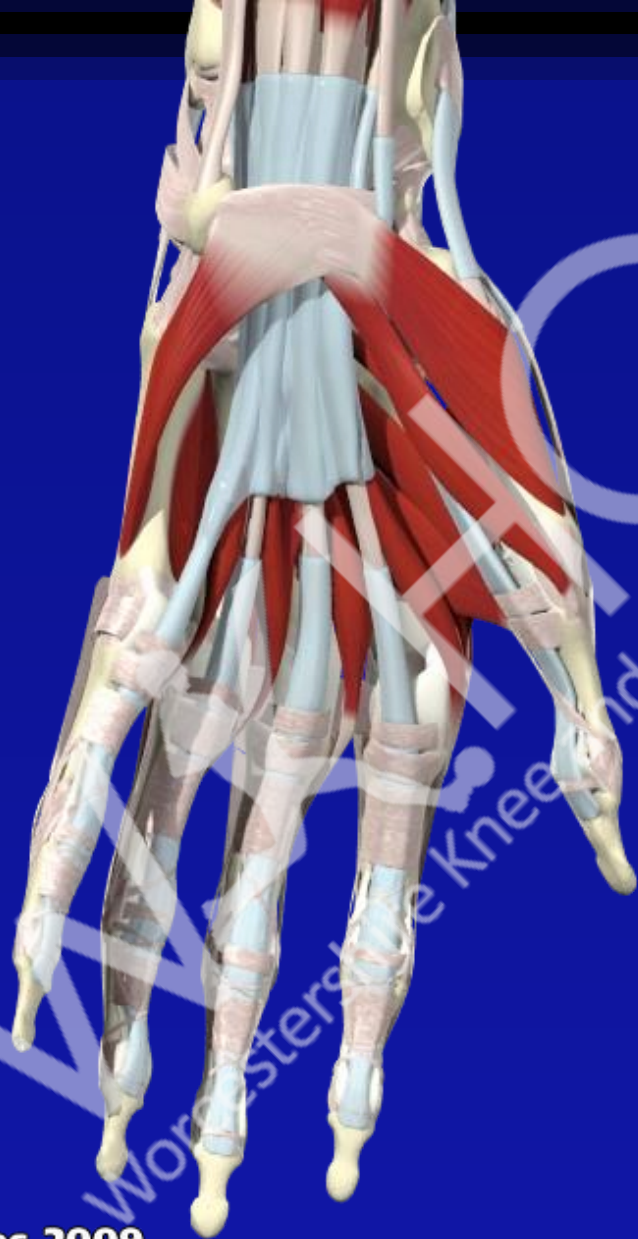

© Primal Pictures 2009



Nadim Aslam
Consultant Sports and Reconstructive Knee and Hip Surgery



1ST CARPOMETACARPAL JOINT

- Affected by osteoarthritis
- Pain over base of thumb
- Worse with 'opening jars'
- Tendancy to drop things due to proprioceptive dysfunction and pain

1ST CARPOMETACARPAL JOINT

- 40mg depomedrone with lidocaine
- Orange needle (25g)
- Pain from periarticular structures therefore intra-articular access not essential, inject close to capsule
- Lateral approach or palmar over tenderest point